What is the best diagnosis?

- A. Granuloma annulare
- B. Inflammatory morphea
- C. Scleromyxedema
- D. Scleredema
- E. Necrobiosis lipoidica

Inflammatory Morphea

Pearls



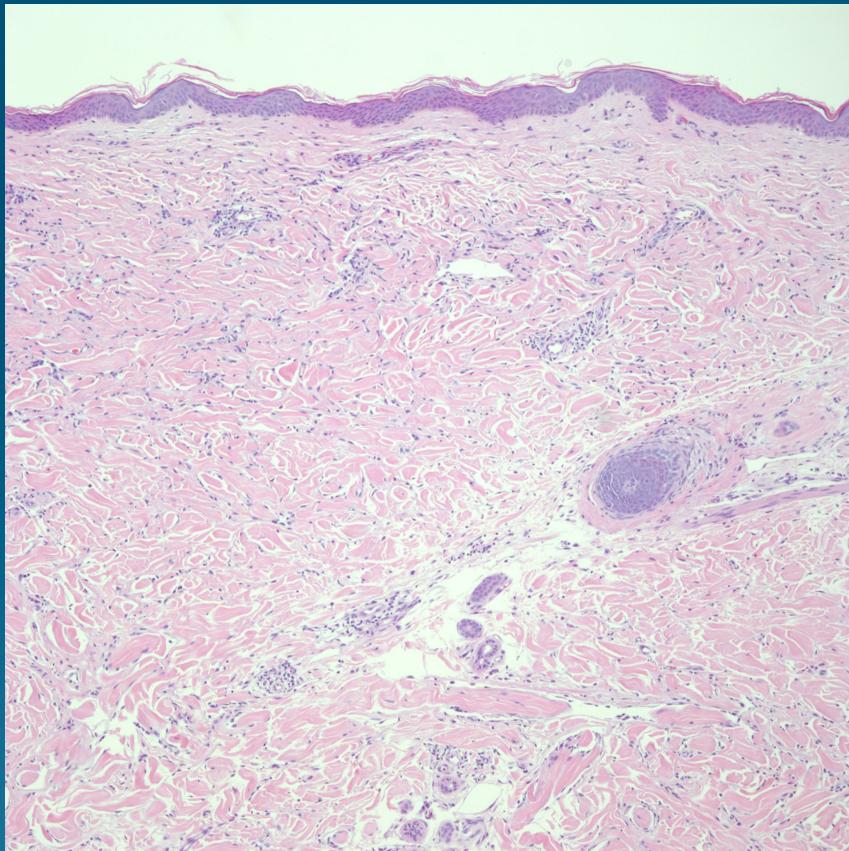

- Superficial and deep perivascular and interstitial mixed cell dermatitis with lymphocytes and plasma cells
- Variable degree of dermal sclerosis depending upon stage of disease
- May show “square biopsy” sign
- Inflammation may extend into subQ fat.